

ANTERIOR OPEN BITE AND THUMB SUCKING

Dr. Romano



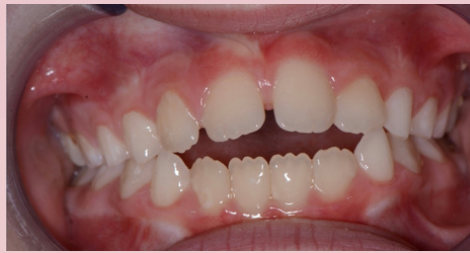

THE PATIENT SUCKS HER THUMB AND PRESENTS AN OPEN BITE
CAUSED BY INCORRECT TONGUE POSTURE.



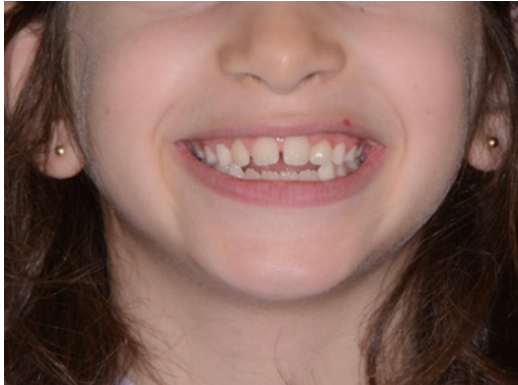

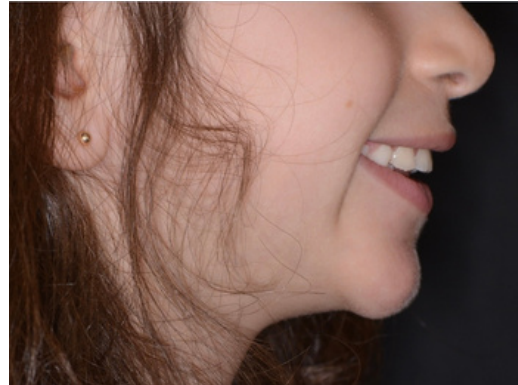

START OF TREATMENT

AFTER 6 MONTHS OF TREATMENT



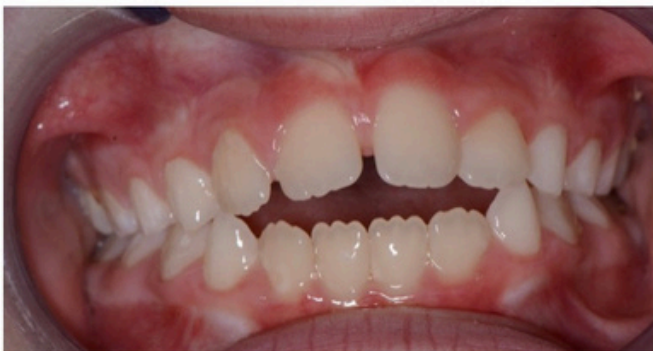

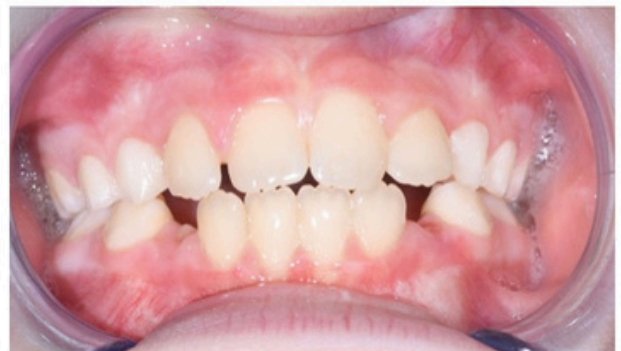

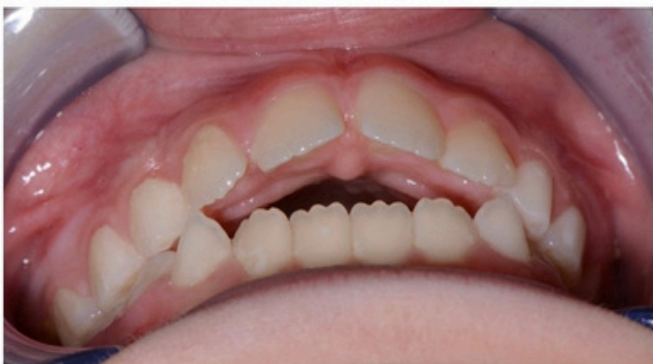

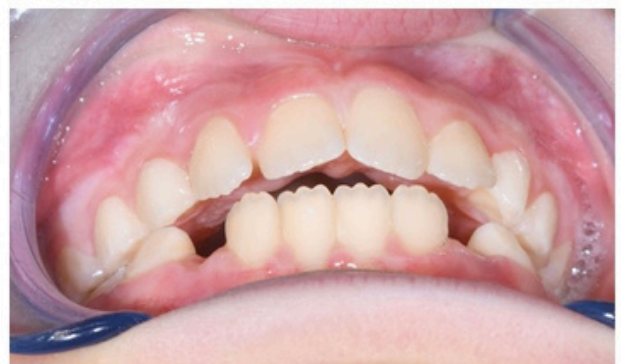

AFTER SIX MONTHS OF TREATMENT, THE
PATIENT SUCCESSFULLY STOPPED THUMB-
SUCTIONING, THE OVERJET WAS REDUCED, AND
THE OVERBITE WAS CORRECTED, ALL
WITHOUT ANY ORTHODONTIC TREATMENT
UP UNTIL THAT POINT.



FROGGY MOUTH